

Patient of the day (Nr 1)

Louisa from Ghana shows vague intestinal discomfort



Read case description
Examine slide during the day
Answer the questions
<books, internet, discuss>

Group discussion at the end of the day

Schistosoma mansoni
± 140x60 µm



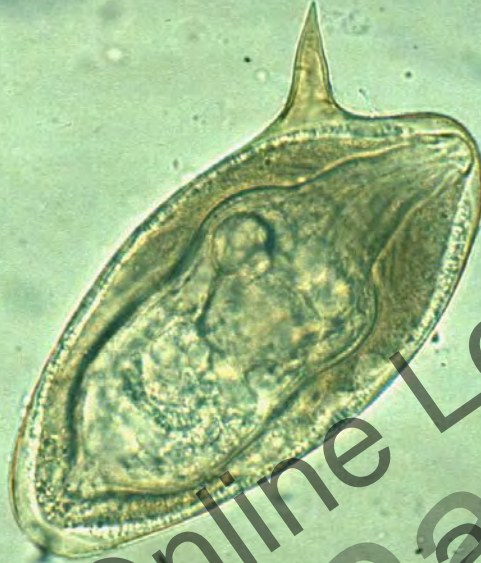

hookworm
± 65x40 µm

